# Implant #9 with Crown

**Background:** AG broke his front tooth with a traumatic accident. His front tooth was fractured and could not be rehabilitated. He wanted to replace this tooth with a dental implant.



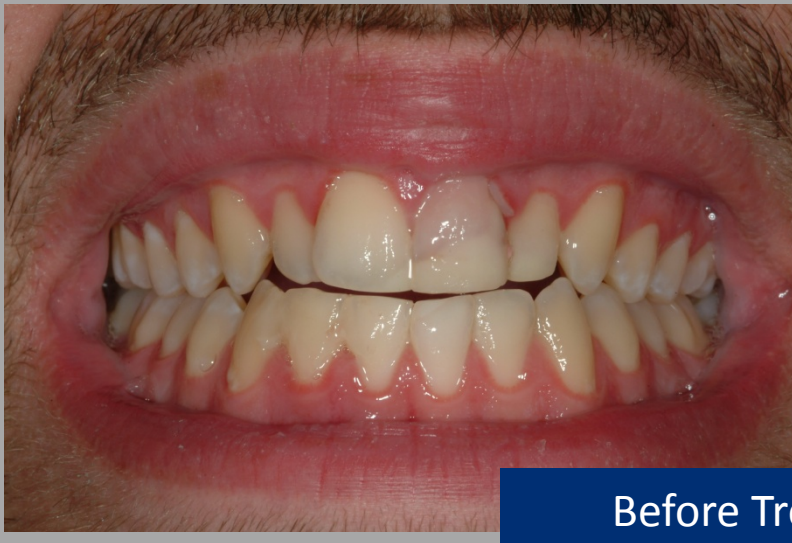

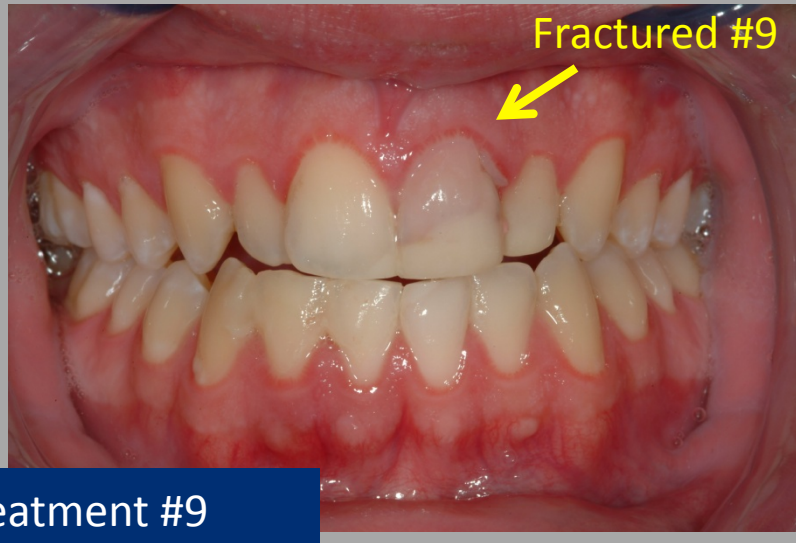

Before Treatment #9



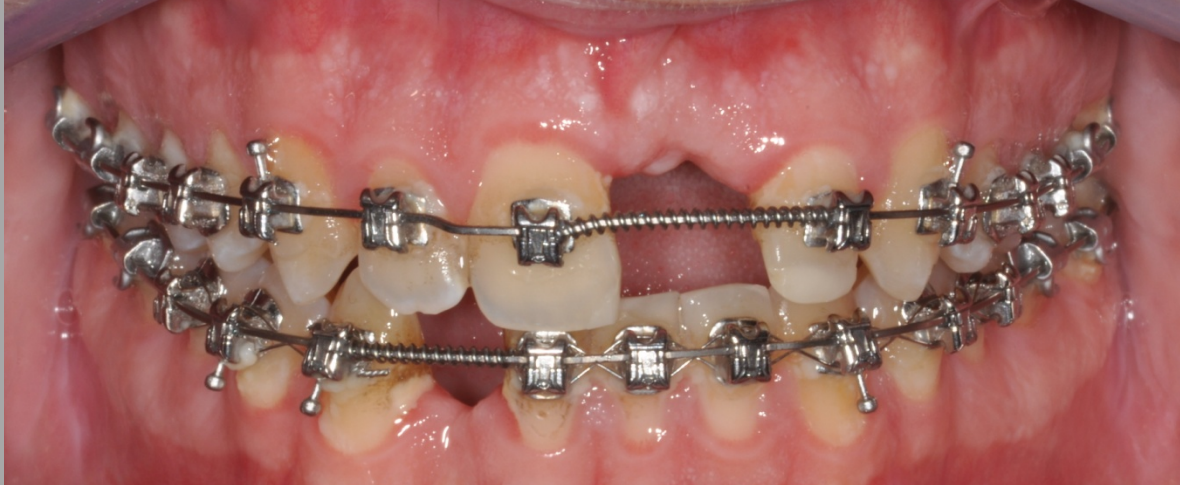

During Orthodontic Therapy



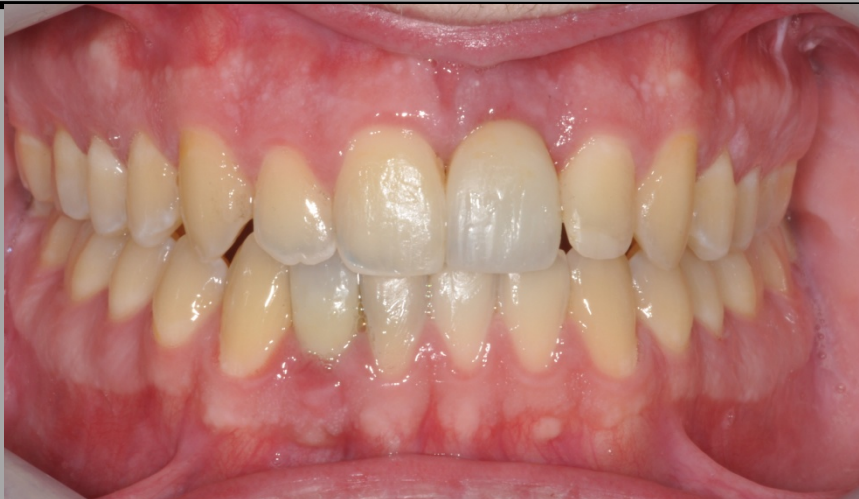

Final Implant Crown #9

**Testimonial:** "I had my front tooth fixed and my entire smile looks better too! Thanks so much!!"  
A.G.- Marlton, NJ