

Implant #9 with Crown

Background: TS had resorption of her tooth and required the tooth to be removed. She wanted a dental implant to replace her failing tooth.



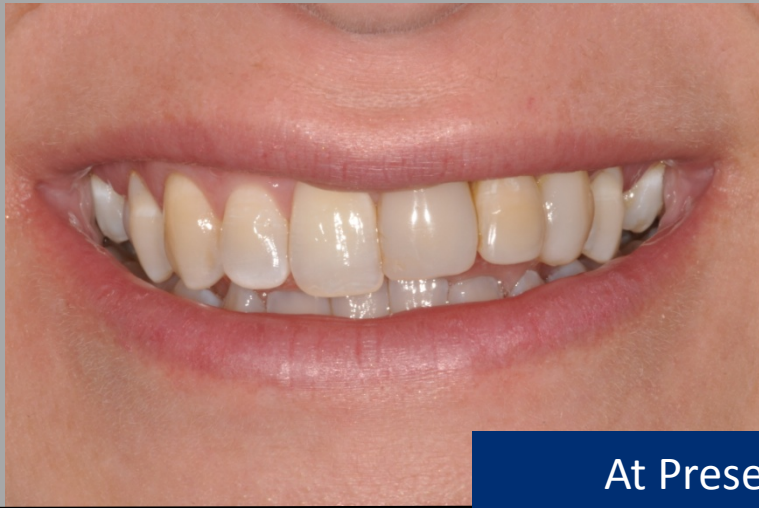

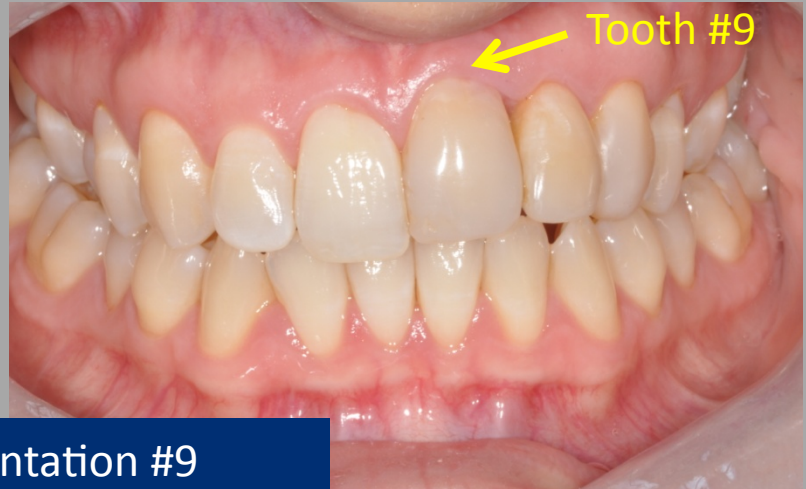

At Presentation #9



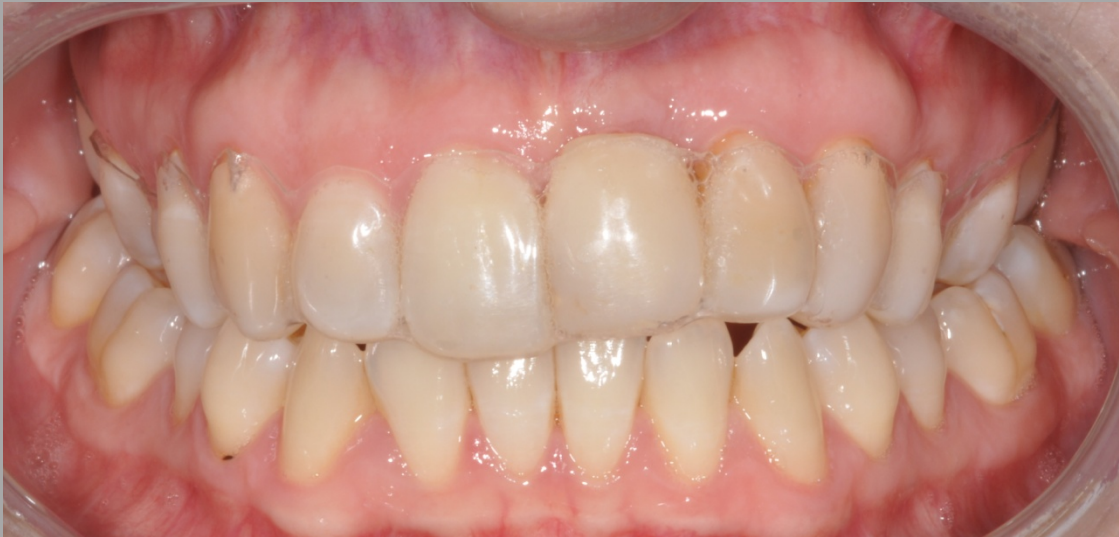

Patient is wearing an essix appliance during integration of implant #9



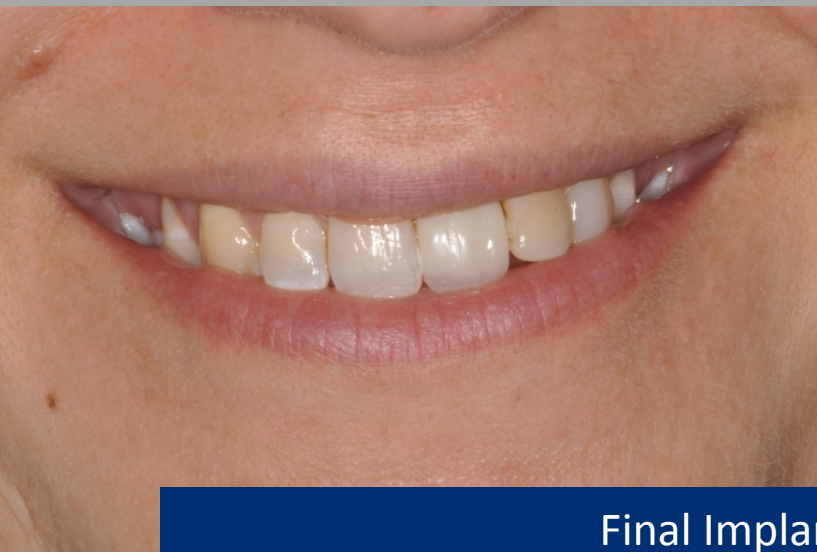

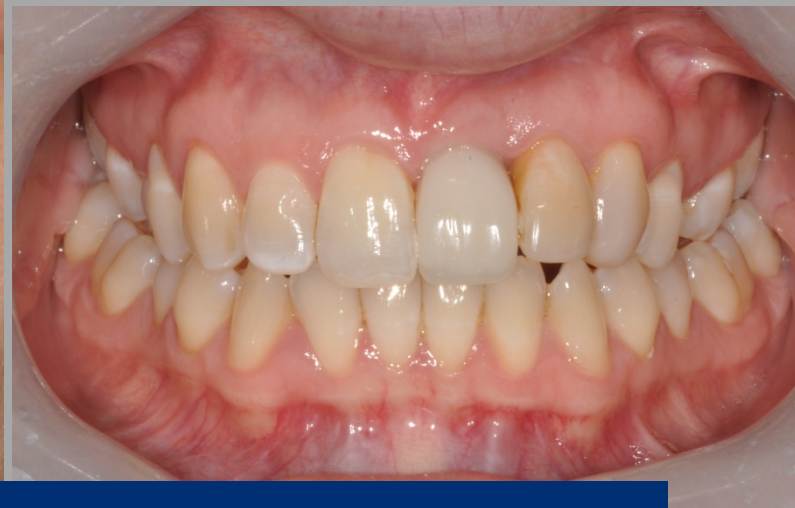

Final Implant Crown #9

Testimonial: "Thank you, thank you! So happy with my final crown! Thanks for everything."
TS - Audubon, NJ