

Gingivectomy #6-11

Background: JV had a thick gum tissue after removing her braces. She required a gingivectomy to reshape her gingiva.



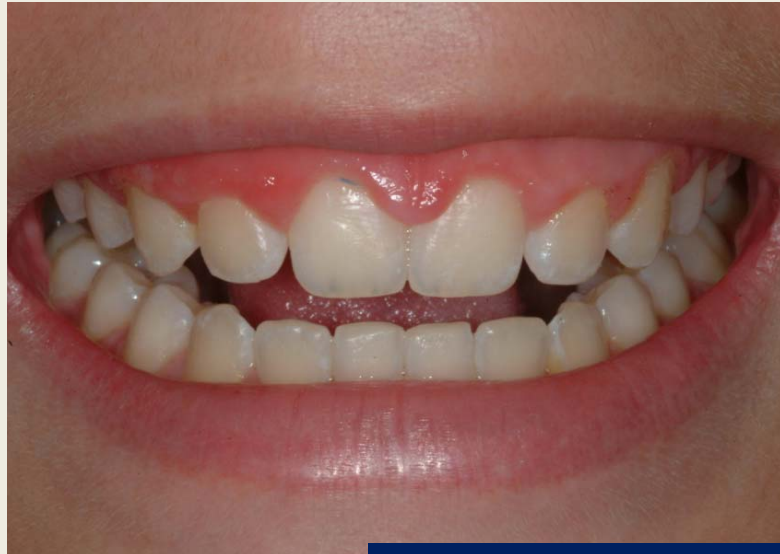

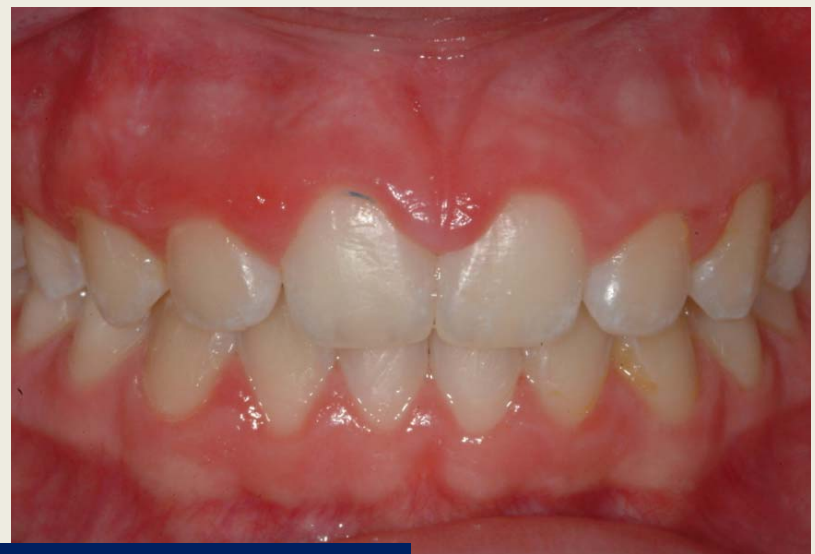

Thick overgrown gum tissue



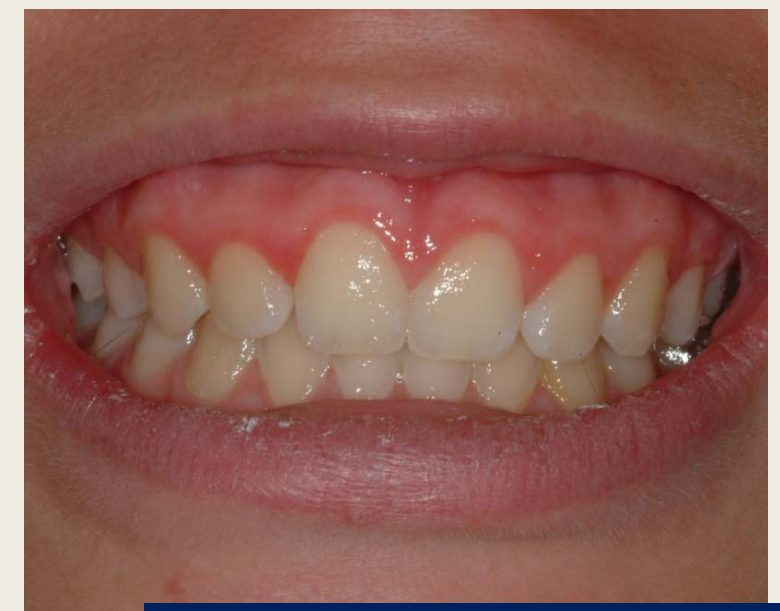

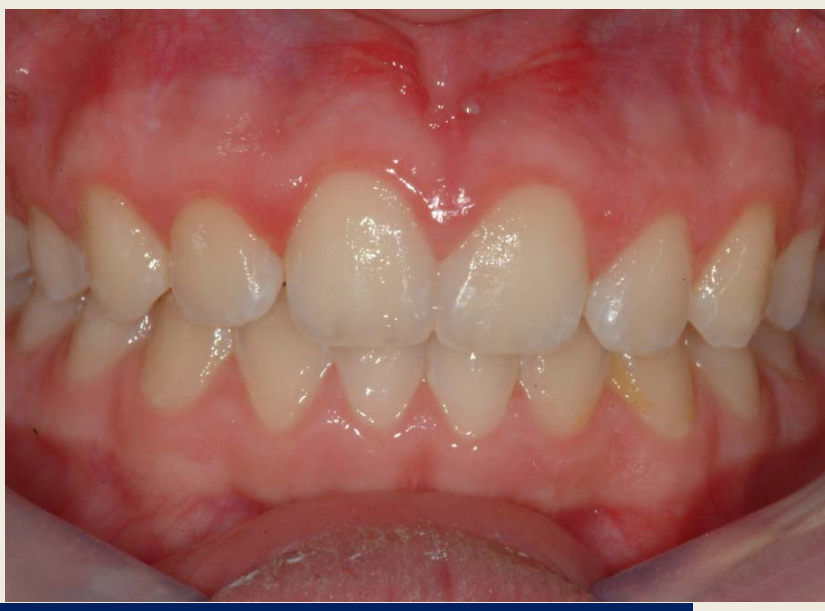

Thinner, healthier gum tissue

Testimonial: “It was easier than I thought and I am happy that I went through with the procedure. Now I have a beautiful smile.” **J.V., Gibbstown, NJ**